Erchonia Medical Employee – Foot Surgery

**3 Week Bone was Healed
2007
July 23rd Surgery
(PL5A Laser)
4, 12, 16, 28 – 180 sec.
2 Times a Day**

Dates of Laser Treatment	
July	August
24 th	1 st
25 th	2 nd
26 th	3 rd
27 th	4 th
28 th	5 th
29 th	6 th
30 th	7 th
31 st	8 th
	9 th
	10 th
	11 th
	12 th
	13 th



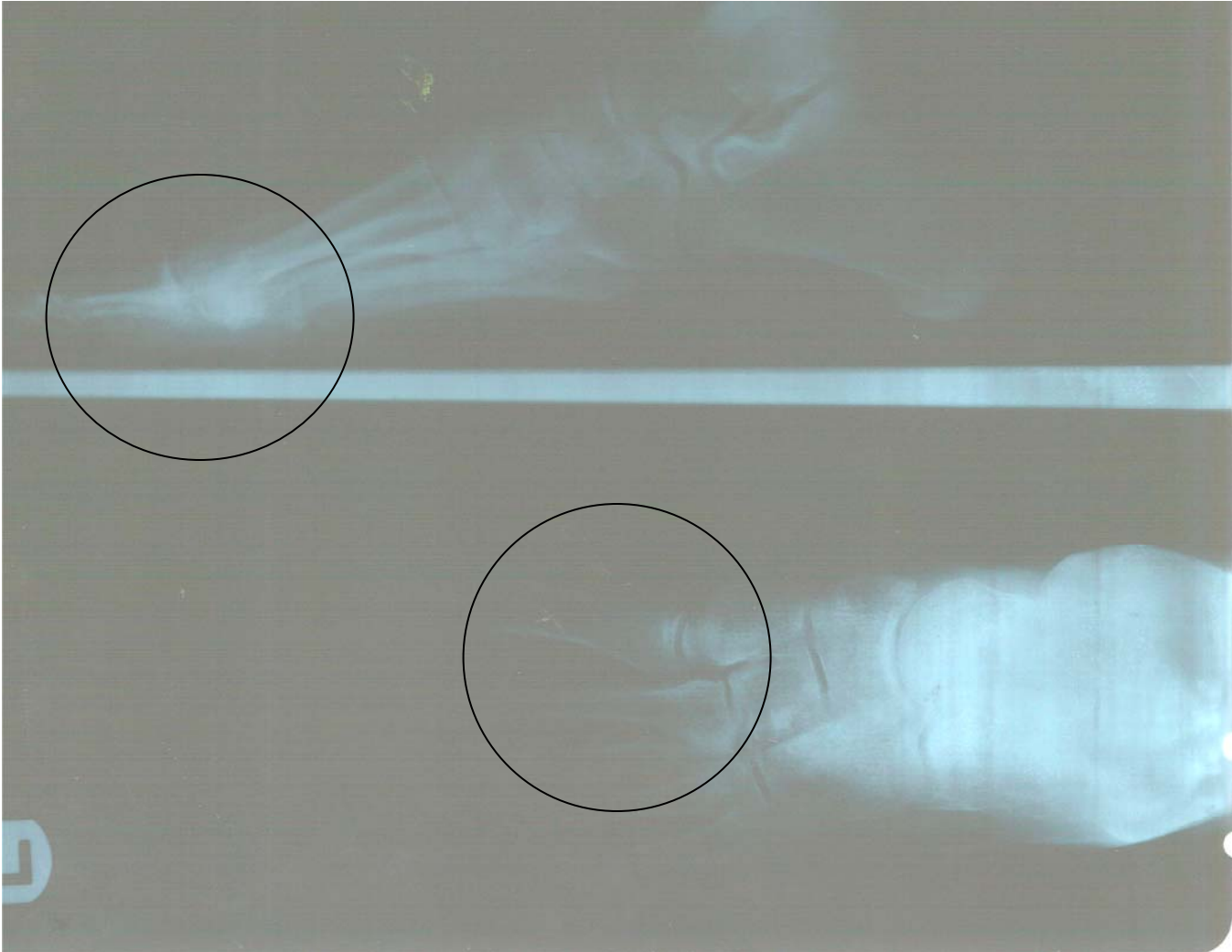

Erchonia Medical Employee – Foot Surgery



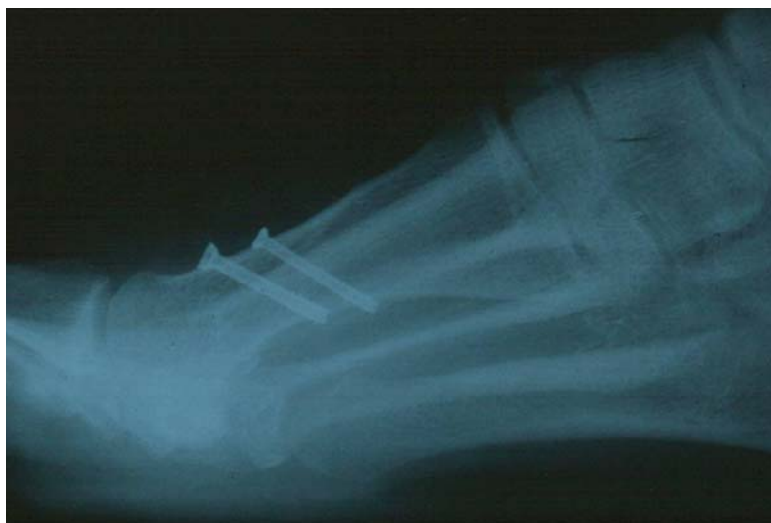

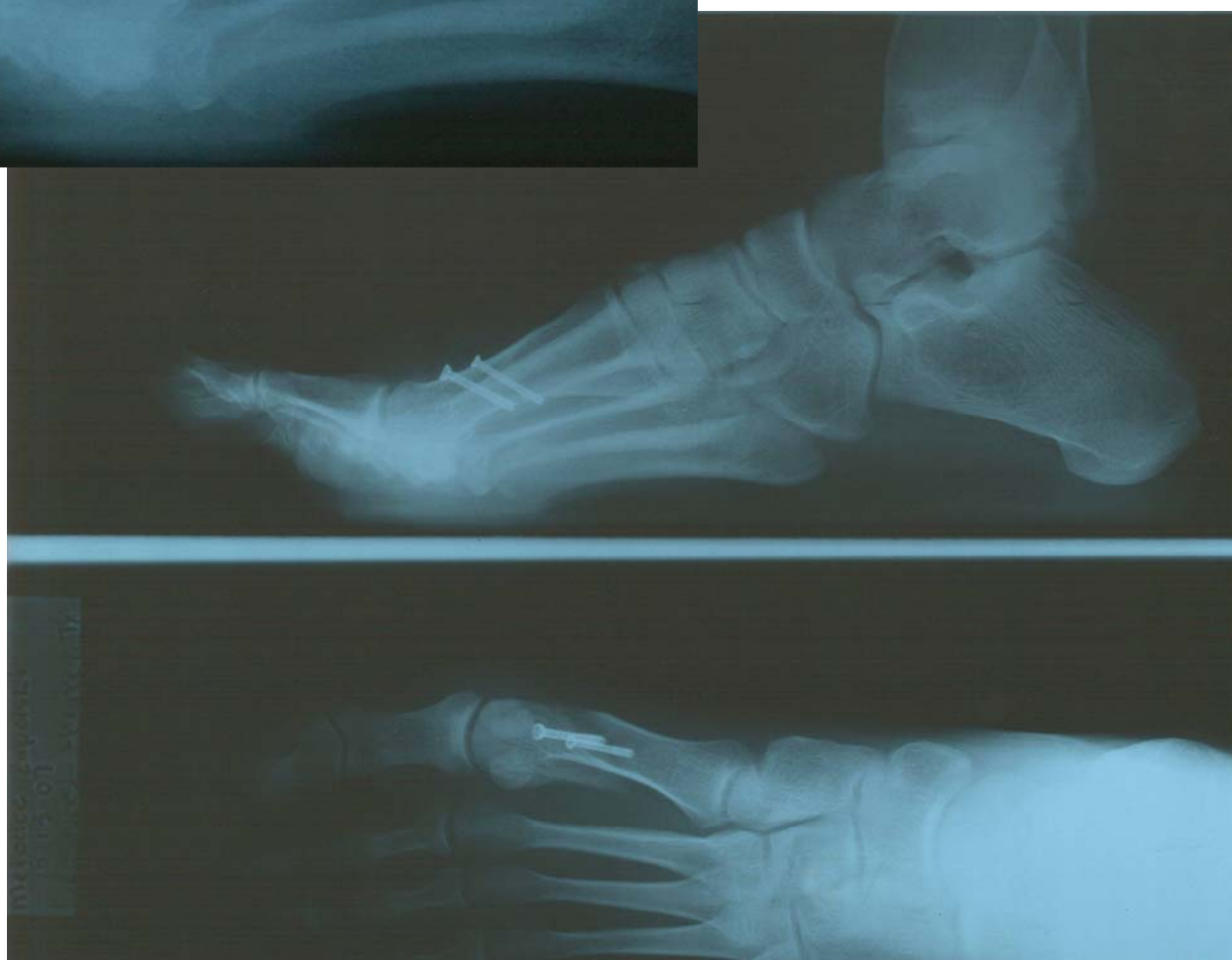

Erchonia Medical Employee – Foot Surgery

Same
2X a Day



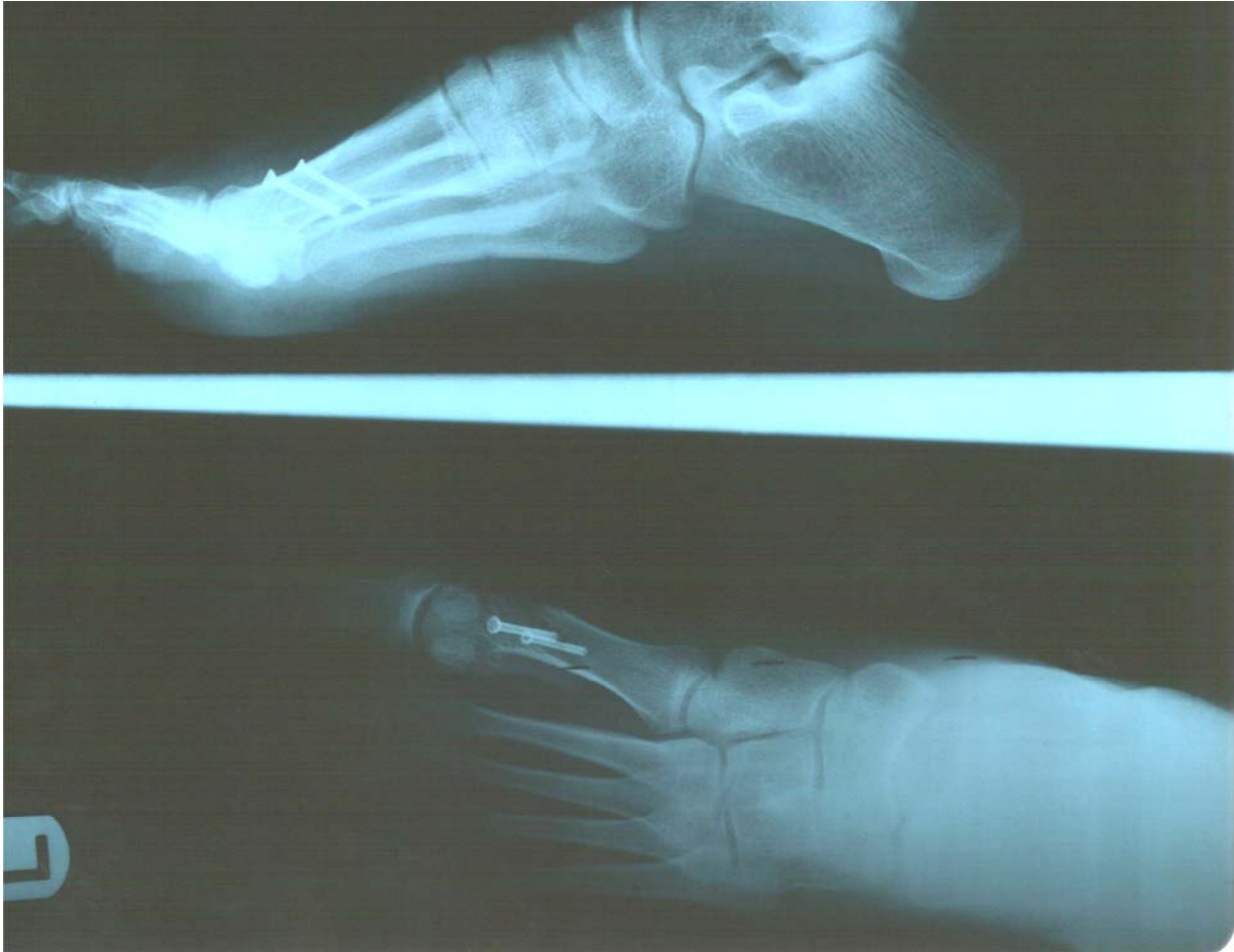

As you see, there is no evidence of a fracture only after 3 weeks. Amazing!